

When DLB, PD, and PSP masquerade as MSA

An autopsy study of 134 patients

OPEN

Shunsuke Koga, MD
Naoya Aoki, MD
Ryan J. Uitti, MD
Jay A. van Gerpen, MD
William P. Cheshire, MD
Keith A. Josephs, MD
Zbigniew K. Wszolek, MD
J. William Langston, MD
Dennis W. Dickson, MD

Correspondence to
Dr. Dickson:
dickson.dennis@mayo.edu

ABSTRACT

Objective: To determine ways to improve diagnostic accuracy of multiple system atrophy (MSA), we assessed the diagnostic process in patients who came to autopsy with antemortem diagnosis of MSA by comparing clinical and pathologic features between those who proved to have MSA and those who did not. We focus on likely explanations for misdiagnosis.

Methods: This is a retrospective review of 134 consecutive patients with an antemortem clinical diagnosis of MSA who came to autopsy with neuropathologic evaluation of the brain. Of the 134 patients, 125 had adequate medical records for review. Clinical and pathologic features were compared between patients with autopsy-confirmed MSA and those with other pathologic diagnoses, including dementia with Lewy bodies (DLB), Parkinson disease (PD), and progressive supranuclear palsy (PSP).

Results: Of the 134 patients with clinically diagnosed MSA, 83 (62%) had the correct diagnosis at autopsy. Pathologically confirmed DLB was the most common misdiagnosis, followed by PSP and PD. Despite meeting pathologic criteria for intermediate to high likelihood of DLB, several patients with DLB did not have dementia and none had significant Alzheimer-type pathology. Autonomic failure was the leading cause of misdiagnosis in DLB and PD, and cerebellar ataxia was the leading cause of misdiagnosis in PSP.

Conclusions: The diagnostic accuracy for MSA was suboptimal in this autopsy study. Pathologically confirmed DLB, PD, and PSP were the most common diseases to masquerade as MSA. This has significant implications not only for patient care, but also for research studies in MSA cases that do not have pathologic confirmation. *Neurology*® 2015;85:404-412

GLOSSARY

ANOVA = analysis of variance; **CDLB** = Consortium on Dementia with Lewy Bodies; **DLB** = dementia with Lewy bodies; **MSA** = multiple system atrophy; **MSA-OPCA** = multiple system atrophy with predominantly olivopontocerebellar involvement; **MSA-SND** = multiple system atrophy with predominantly striatonigral involvement; **MSA-SND/OPCA** = multiple system atrophy with equally severe involvement of striatonigral and olivopontocerebellar systems; **NFT** = neurofibrillary tangle; **PD** = Parkinson disease; **PSP** = progressive supranuclear palsy; **PSP-C** = progressive supranuclear palsy with cerebellar ataxia; **RBD** = REM sleep behavior disorder.

Multiple system atrophy (MSA) is a sporadic, progressive neurodegenerative disorder characterized by a variable combination of autonomic failure, parkinsonism, cerebellar ataxia, and pyramidal symptoms.¹⁻³ The current diagnostic criteria for MSA stipulate 3 levels of diagnostic certainty—possible, probable, and definite MSA, with the latter requiring autopsy confirmation.⁴ In spite of well-established clinical criteria for MSA, antemortem diagnosis is difficult. Previous autopsy studies revealed a wide range of diagnostic accuracy—between 29% and 86%.^{1,5,6} Misdiagnosis has often been with other neurodegenerative diseases that share clinical features with MSA. Difficulty in clinical diagnosis of MSA can also occur when MSA coexists with other neurodegenerative disease processes, such as Alzheimer-type pathology, Lewy-related

From the Departments of Neuroscience (S.K., N.A., D.W.D.) and Neurology (R.J.U., J.A.v.G., W.P.C., Z.K.W.), Mayo Clinic, Jacksonville, FL; the Department of Neurology (Behavioural Neurology) (K.A.J.), Mayo Clinic, Rochester, MN; and The Parkinson's Institute and Clinical Center (J.W.L.), Sunnyvale, CA.

Go to Neurology.org for full disclosures. Funding information and disclosures deemed relevant by the authors, if any, are provided at the end of the article. The Article Processing Charge was paid by The Robert E. Jacoby Professorship in Alzheimer's Research to D.W.D.

This is an open access article distributed under the terms of the Creative Commons Attribution-NonCommercial-NoDerivatives License 4.0 (CC BY-NC-ND), which permits downloading and sharing the work provided it is properly cited. The work cannot be changed in any way or used commercially.

pathology,⁷ or tauopathy,⁸ a problem that be-
 devils clinical diagnosis in virtually all of these
 diseases.

To assess the accuracy of clinical diagnosis
 of MSA, we examined the neuropathology of
 134 patients who were clinically diagnosed
 with MSA at the time of death. We reviewed
 medical records to identify possible reasons
 for misdiagnosis.

METHODS Subjects. We identified 134 consecutive patients
 with clinically diagnosed MSA whose brains were sent to the
 Mayo Clinic brain bank between 1998 and 2014 from 37 states
 and 1 province of Canada. Brain autopsies were obtained after
 consent of the legal next of kin and are considered exempt from
 human subject research. The Mayo Clinic brain bank operates
 under protocols approved by the Mayo Clinic institutional review
 board. Most patients were white; 7 were Asian, 1 was Pacific
 Islander, and 1 was African American. We reviewed medical re-
 cords of 125 patients with adequate documentation. The study
 design is shown schematically in the figure.

Neuropathologic assessment. All cases underwent a standard-
 ized neuropathologic assessment for Alzheimer-type and Lewy-
 related pathologies as previously reported.⁹ Braak neurofibrillary
 tangle (NFT) stage¹⁰ and Thal amyloid phase¹¹ were assigned to
 each case based upon thioflavin S fluorescent microscopy.
 Immunohistochemistry for α -synuclein (NACP; 1:3,000) was
 used to establish neuropathologic diagnosis of MSA.¹² MSA was
 subclassified as MSA with predominantly striatonigral involvement
 (MSA-SND), MSA with predominantly olivopontocerebellar
 involvement (MSA-OPCA), and MSA with equally severe
 involvement of striatonigral and olivopontocerebellar systems
 (MSA-SND/OPCA).⁷ Lewy-related pathology was assessed in
 cortex, amygdala, basal forebrain, and brainstem, and classified as
 brainstem, transitional, or diffuse Lewy body disease.¹³ Lewy body
 subtype and degree of Alzheimer-type pathology were used to
 classify cases as low, intermediate, or high likelihood of dementia
 with Lewy bodies (DLB) according to the Third Consortium on
 Dementia with Lewy Bodies (CDLB) recommendations¹⁴; a
 pathologic diagnosis of DLB was assigned to cases with
 intermediate or high likelihood of CDLB. A pathologic diagnosis

of Parkinson disease (PD) required moderate to severe neuronal loss
 in the substantia nigra and CDLB scores of low likelihood.¹⁵

Clinical assessment. A neurologist (S.K.) abstracted the follow-
 ing information from medical records collected throughout the
 course of disease and entered it into a database: sex, age at symp-
 tomatic onset, age at death, family history of neurologic disease,
 initial and final clinical diagnoses, signs and symptoms during
 the disease course and their timing, and neurologic findings as
 documented by a neurologist or movement disorder specialist.
 For each patient, a particular clinical symptom or sign was consid-
 ered present if specifically stated as present in the clinical records.
 If clinical symptoms or signs were not described, then for the pur-
 pose of analysis, they were considered to be absent, except in the
 case of levodopa responsiveness. The following symptoms and
 neurologic signs were abstracted from medical records: orthostatic
 hypotension, syncope, dizziness, urinary incontinence, constipa-
 tion, erectile dysfunction, asymmetry of parkinsonism, resting
 tremor, bradykinesia, axial/limb rigidity, falls, early falls (defined
 as occurring within 1 year of symptomatic onset), gait ataxia, limb
 ataxia, nystagmus, vertical gaze palsy, pyramidal signs (spasticity,
 hyperreflexia, and Babinski sign), cognitive impairment, visual
 hallucinations, and REM sleep behavior disorder (RBD). Ortho-
 static hypotension was considered to be positive if there was docu-
 mented blood pressure drop of at least 30/15 mm Hg (according
 to MSA criteria⁴) or patients were medicated for orthostatic hypo-
 tension (e.g., fludrocortisone, midodrine). Patients were consid-
 ered to have cognitive impairment if at least short-term memory loss,
 disorientation, or executive dysfunction were diagnosed by a
 physician, or there were recorded complaints of these symptoms by
 the patient or their family members. RBD was positive if found on
 polysomnography or if it was clinically suspected based upon
 behavioral descriptions of the bed partner and noted by a physician.
 The degree of levodopa responsiveness was recorded as no response,
 partial response, or good response. The information on symptoms was
 gathered from a combination of medical records, pathology records
 summarizing clinical history, or a brain bank questionnaire filled out
 by a close family member. The questionnaire included the clinical
 diagnosis, age at onset of symptoms, family history, initial symptoms,
 clinical symptoms (disorientation, agitation, hallucinations, tremors,
 stiffness, difficulty walking, fluctuating course, violent outbursts,
 eating disorder, wandering, weight loss, sleep disorder, visual
 problems, delusions, falls, personality changes, and other
 noteworthy symptoms), hand dominance, specialty of the physician
 (neurology, psychology, or psychiatry), and medications. All patients
 were retrospectively assigned a diagnosis of probable or possible MSA
 from available clinical information according to the second consensus
 criteria of MSA.⁴

Given the retrospective nature of the study, the quality of avail-
 able medical records was variable, and a score was devised to provide
 a means to assess possible bias that might be related to differential
 completeness of clinical information with respect to pathologic
 diagnostic groups: 0, inadequate clinical records; 1, only the brain
 bank questionnaire; 2, clinical records from general practitioners;
 3, clinical records from neurologists; 4, clinical records from move-
 ment disorder specialists.

Neuroimaging assessment. To assess MRI findings, the fol-
 lowing features were abstracted from both radiology reports and
 interpretations of the physician of record: atrophy of cerebral cor-
 tex, cerebellum, brainstem, and putamen, abnormal signal inten-
 sity in putamen, and specific description suggesting a certain
 diagnosis such as a hot cross bun sign and a hummingbird sign.
 For the subset of patients evaluated at Mayo Clinic, digitized
 scans were reviewed.

Figure Flow chart of study design



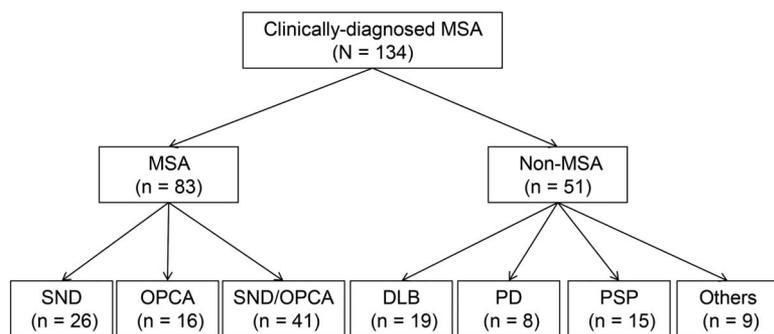

DLB = dementia with Lewy bodies; MSA = multiple system atrophy; PD = Parkinson disease;
 PSP = progressive supranuclear palsy; OPCA = predominantly olivopontocerebellar involve-
 ment type of multiple system atrophy; SND = predominantly striatonigral involvement
 type of multiple system atrophy; SND/OPCA = equally severe striatonigral and olivopontocere-
 bellar involvement type of multiple system atrophy.

Statistical analyses. All statistical analyses were performed in SigmaPlot 11.0 (Systat Software, San Jose, CA). A χ^2 test was performed for group comparisons of categorical data. Analysis of variance (ANOVA) on ranks, followed by Dunn post hoc test, or one-way ANOVA, followed by post hoc Holm-Sidak test, were used for analyses of continuous variables as appropriate. *p* Values <0.05 were considered statistically significant. To adjust for age at death, multivariable logistic regression models were built for each combination of the pathologic groups using the significant pathologic variables from univariate analyses.

RESULTS Brains of 134 patients with a clinical diagnosis of MSA were received by the brain bank in the time frame of the study, and 83 (62%) met pathologic criteria for MSA (figure). Demographic information for the 134 patients is listed in table 1. The breakdown of the 51 misdiagnosed patients by pathologic diagnosis is as follows: DLB in 19 (37%),

progressive supranuclear palsy (PSP) in 15 (29%), PD in 8 (15%), and other disorders in 9 (18%) (including 2 corticobasal degeneration and 2 vascular parkinsonism, as well as 5 miscellaneous disorders). The proportion of patients included in final clinico-pathologic analyses after exclusion of those with inadequate medical records was similar for the 4 major pathologic groups (i.e., MSA, DLB, PD, and PSP). The diagnostic accuracy was not different between general neurologists (33/53, 62%) and movement disorder specialists (35/56, 63%). After retrospective assessment of clinical features, 49 patients were judged to fulfill the criteria for probable MSA, 35 for possible MSA, and the remaining 41 were not assigned to levels of diagnostic certainty due to lack of adequate clinical information (e.g., levodopa

Table 1 Demographic and pathologic features of pathologically diagnosed MSA compared with non-MSA

Features	MSA	Non-MSA				<i>p</i> Value
		DLB	PD	PSP	Others	
Demographic features						
Number of patients	83	19	8	15	9	
Male, % (n)	60 (50/83)	81 (16/19)	75 (6/8)	60 (9/15)	44 (4/9)	0.12
Patients with clinical records, % (n)	95 (79/83)	93 (18/19)	88 (7/8)	93 (14/15)	78 (7/9)	0.97
Quality of clinical records, median (25th, 75th percentile)	3 (3, 4)	4 (3, 4)	4 (3, 4)	3 (1, 4)	3 (3, 4)	0.73
Age at onset, mean \pm SD	57 \pm 9	63 \pm 10	68 \pm 8 ^a	66 \pm 11 ^a	59 \pm 4	<0.001
Age at death, mean \pm SD	65 \pm 8	72 \pm 9 ^a	77 \pm 8 ^b	74 \pm 9 ^b	68 \pm 3	<0.001
Symptoms duration, mean \pm SD	8.4 \pm 3.7	9.0 \pm 3.8	9.4 \pm 5.5	8.1 \pm 3	8.7 \pm 4.1	0.95
FH of parkinsonism, % (n)	11 (9/79)	22 (4/18)	0 (0/7)	7 (1/14)	43 (3/7)	0.38
FH of dementia, % (n)	13 (10/79)	22 (4/18)	14 (1/7)	21 (3/14)	0 (0/7)	0.68
Pathologic features						
Brain weight, g, mean \pm SD	1,219 \pm 142	1,245 \pm 167	1,192 \pm 96	1,175 \pm 236	1,144 \pm 209	0.47
Braak NFT stage, median (25th, 75th percentile)	I (0, II)	III (II, III) ^a	II (II, III) ^a	II (I, III)	I (I, II)	0.001
Thal A β phase, median (25th, 75th percentile)	0 (0, 1)	2 (1, 3) ^a	2 (0, 2)	0 (0, 3)	0 (0, 1)	0.008
Lewy-related pathology, % (n)	8 (7/83)	100 (19/19)	100 (8/8)	0 (0/14)	22 (2/9)	—
Brainstem subtype, % (n)	86 (6/7)	0 (0/19)	100 (8/8)	—	22 (2/9)	—
Transitional subtype, % (n)	14 (1/7)	63 (12/19)	0 (0/8)	—	0 (0/9)	—
Diffuse subtype, % (n)	0 (0/7)	37 (7/19)	0 (0/8)	—	0 (0/9)	—
Variant of MSA, % (n)						
MSA-SND	31 (26/83)	—	—	—	—	—
MSA-OPCA	19 (16/83)	—	—	—	—	—
MSA-SND/OPCA	49 (41/83)	—	—	—	—	—

Abbreviations: A β = β -amyloid; DLB = dementia with Lewy bodies; FH = family history; MSA = multiple system atrophy; MSA-OPCA = multiple system atrophy with predominantly olivopontocerebellar involvement; MSA-SND = multiple system atrophy with predominantly striatonigral involvement; MSA-SND/OPCA = multiple system atrophy with equally severe striatonigral and olivopontocerebellar involvement; NFT = neurofibrillary tangle; PD = Parkinson disease; PSP = progressive supranuclear palsy.

^a*p* < 0.05, MSA vs DLB, PD, or PSP.

^b*p* < 0.01, MSA vs PD, or PSP.

responsiveness). The diagnostic accuracy was 71% in probable MSA and 60% in possible MSA. Correctly diagnosed patients with MSA had a younger age at onset and age at death than patients with PD or PSP, but duration of symptoms did not differ.

Although the brain weights did not differ among the 4 groups, Braak NFT stage in both DLB and PD and Thal amyloid phase in DLB were higher than in MSA (table 1). In a multiple logistic regression analysis adjusting for age at death, the difference for Thal amyloid phase was higher in DLB than in MSA (odds ratio 1.5, 95% confidence interval 1.05–2.26, $p = 0.028$), but differences in Braak NFT stage in DLB and PD were not significant. The breakdown of Lewy-related pathology and pathologic variants of MSA is summarized in table 1.

Table 2 lists the frequency of clinical features in autopsy-confirmed MSA, DLB, PD, and PSP.

Comparing MSA and DLB, urinary incontinence, limb ataxia, nystagmus, and pyramidal signs were more frequent in MSA. Cognitive impairment and visual hallucinations were more frequent in DLB. Comparing MSA and PD, urinary incontinence was less frequent and visual hallucinations were more frequent in PD. Comparing MSA and PSP, urinary incontinence, constipation, orthostatic hypotension, and RBD were more frequent in MSA. Vertical gaze palsy was more frequent in PSP. Frequency of levodopa responsiveness and average Mini-Mental State Examination score were not different among the groups.

To clarify the factors that led to misdiagnosis, we summarized initial diagnosis, final diagnosis, reasons for diagnosing MSA, and pathologic features in 34 pathologically confirmed patients (18 DLB, 6 PD, and 10 PSP) with the best medical documentation (i.e., scores 3–4), since records with quality scores

Table 2 Clinical features of pathologically diagnosed MSA compared with non-MSA

Features	MSA	Non-MSA				p Value
		DLB	PD	PSP	Others	
Symptoms						
Syncope	35 (28/79)	61 (11/18)	29 (2/7)	21 (3/14)	29 (2/7)	0.06
Dizziness	32 (25/79)	56 (10/18)	43 (3/7)	21 (3/14)	29 (2/7)	0.17
Urinary incontinence	84 (66/79)	50 (9/18) ^a	43 (3/7) ^a	50 (7/14) ^a	29 (2/7)	0.001
Constipation	62 (49/79)	50 (9/18)	43 (3/7)	14 (2/14) ^a	29 (2/7)	0.01
Erectile dysfunction	60 (29/48)	33 (5/15)	20 (1/5)	25 (2/8)	50 (2/4)	0.06
Falls	72 (57/79)	72 (13/18)	71 (5/7)	93 (13/14)	57 (4/7)	0.40
Early falls	13 (10/79)	28 (5/18)	0 (0/7)	29 (4/14)	14 (1/7)	0.14
Cognitive impairment	37 (29/79)	89 (16/18) ^a	71 (5/7)	64 (9/14)	71 (5/7)	<0.001
Last available MMSE	28 ± 2 (16/79)	25 ± 3 (9/18)	28 ± 2 (2/7)	28 ± 1 (2/14)	22 ± 6 (2/9)	0.08
Visual hallucinations	13 (10/79)	56 (10/18) ^a	57 (4/7) ^a	29 (4/14)	29 (2/7)	<0.001
RBD	37 (29/79)	28 (5/18)	0 (0/7)	7 (1/14) ^a	0 (0/7)	0.04
Neurologic signs						
Orthostatic hypotension	57 (45/79)	72 (13/18)	71 (5/7)	14 (2/14) ^a	29 (2/7)	0.006
Asymmetric parkinsonism	41 (32/79)	56 (10/18)	29 (2/7)	29 (4/14)	0 (0/7)	0.40
Resting tremor	30 (24/79)	39 (7/18)	43 (3/7)	7 (1/14)	0 (0/7)	0.19
Bradykinesia	68 (54/79)	78 (14/18)	71 (5/7)	36 (5/14)	43 (3/7)	0.07
Rigidity	84 (66/79)	89 (16/18)	86 (6/7)	64 (9/14)	71 (5/7)	0.29
Postural instability	56 (44/79)	67 (12/18)	29 (2/7)	43 (6/14)	43 (3/7)	0.15
Gait ataxia	29 (23/79)	11 (2/18)	0 (0/7)	43 (6/14)	29 (2/7)	0.07
Limb ataxia	48 (38/79)	6 (1/18) ^a	29 (2/7)	43 (6/14)	14 (1/7)	0.009
Nystagmus	23 (18/79)	0 (0/18) ^a	0 (0/7)	7 (1/14)	0 (0/7)	0.04
Vertical gaze palsy	14 (11/79)	22 (4/18)	0 (0/7)	57 (8/14) ^a	29 (2/7)	0.001
Pyramidal sign	41 (32/79)	11 (2/18) ^a	14 (1/7)	14 (2/14)	29 (2/7)	0.02

Abbreviations: DLB = dementia with Lewy bodies; MMSE = Mini-Mental State Examination; MSA = multiple system atrophy; PD = Parkinson disease; PSP = progressive supranuclear palsy; RBD = REM sleep behavioral disorder.

Values are % (n) or mean ± SD (n).

^a $p < 0.05$, MSA vs DLB, PD, or PSP.

of 2 or less usually did not describe the rationalization for diagnosing MSA (table 3). The most frequent reason for misdiagnosing DLB as MSA was autonomic failure. Seventeen of 18 patients with DLB presented with autonomic failure, which was

specifically mentioned as the reason for reaching a clinical diagnosis of MSA in 14 patients. Seven patients were given a diagnosis of MSA as an initial diagnosis because of autonomic failure. Similar to DLB, autonomic failure was the most frequent reason

Table 3 Clinical and pathologic features of 34 patients masquerading as MSA

Pathologic diagnosis	Age, y	Initial diagnosis	Final diagnosis	Reason for diagnosing MSA	Braak NFT stage	Thal A β phase	Lewy body type	CDLB
DLB-1	74	Dementia	MSA vs PD	Pism	IV	5	D	High
DLB-2	84	PD	MSA	NA	IV	3	D	High
DLB-3	79	PD	MSA	AF	IV	3	D	High
DLB-4	75	PD	MSA	AF	III	1	D	High
DLB-5	59	MSA	MSA	AF, Pism	II	2	D	High
DLB-6	71	ET	MSA-P	AF	I	4	D	High
DLB-7	63	MSA	MSA	AF, RBD, LDU	I	2	D	High
DLB-8	85	AD	MSA-P	LDU	II	0	T	High
DLB-9	50	PD	MSA	AF, LDU	II	1	T	High
DLB-10	70	PD	MSA	N/A	I	3	T	High
DLB-11	79	MSA	MSA	AF	I	2	T	High
DLB-12	62	MSA	MSA	AF	I	1	T	High
DLB-13	70	MSA	MSA	AF	I	0	T	High
DLB-14	73	MSA	MSA	AF	IV	3	T	Intermediate
DLB-15	77	MSA	MSA-P	AF, LDU, dysphagia	III	5	T	Intermediate
DLB-16	78	TIA	MSA	AF	III	3	T	Intermediate
DLB-17	74	Pism and MND	MSA	AF	III	0	T	Intermediate
DLB-18	69	PD	MSA	AF	III	0	T	Intermediate
PD-1	77	PD	MSA	AF	III	2	B	Low
PD-2	81	MSA	MSA	AF	III	1	B	Low
PD-3	87	PD	MSA	NA	III	0	B	Low
PD-4	80	MSA	MSA	AF	II	0	B	Low
PD-5	62	MSA	MSA	AF	I	2	B	Low
PD-6	70	PD	MSA	AF	I	0	B	Low
PSP-1	83	MSA	MSA	AF	IV	3	—	—
PSP-2	81	MSA	MSA vs SCA	CA	IV	0	—	—
PSP-3	73	PSP	MSA	CA	III	2	—	—
PSP-4	70	PSP vs MSA	PSP vs MSA	LDU	II	0	—	—
PSP-5	70	Pism	MSA-P	AF, LDU	II	0	—	—
PSP-6	87	MSA vs PSP	MSA	CA	II	0	—	—
PSP-7	60	PD	MSA	AF	II	0	—	—
PSP-8	84	PSP vs MSA	PSP vs MSA	CA	I	0	—	—
PSP-9	74	MSA-C	MSA-C	CA	0	0	—	—
PSP-10	71	Alcohol ataxia	MSA	AF	0	0	—	—

Abbreviations: A β = amyloid- β ; AD = Alzheimer disease; AF = autonomic failure; B = brainstem type; CA = cerebellar ataxia; CDLB = likelihood of dementia with Lewy bodies based on the Third Consortium on Dementia with Lewy Bodies; D = diffuse type; DLB = dementia with Lewy bodies; ET = essential tremor; LDU = L-dopa unresponsiveness; MND = motor neuron disease; MSA = multiple system atrophy; MSA-C = multiple system atrophy with predominant cerebellar ataxia variant; MSA-P = multiple system atrophy with predominant parkinsonism variant; NA = not available; NFT = neurofibrillary tangle; PD = Parkinson disease; Pism = parkinsonism; PSP = progressive supranuclear palsy; SCA = spinocerebellar ataxia; T = transitional type; VH = visual hallucinations.

for misdiagnosing PD as MSA. It is worth noting that 3 patients with PD with severe autonomic failure early in the disease course were diagnosed with MSA. In contrast to DLB and PD, the most frequent reason for misdiagnosing PSP as MSA was the presence of cerebellar ataxia. Three patients with PSP presented with cerebellar ataxia as the initial clinical feature, and 4 other patients developed ataxia (limb ataxia in 6, gait ataxia in 6, and ataxic speech in 2) during the course of the disease. Eight patients with PSP also had signs or symptoms of autonomic failure, and 7 patients had vertical gaze palsy.

We chose patients with at least moderate quality medical records (i.e., scores 2–4) and compared MRI findings in MSA, DLB, PD, and PSP (table 4). Although the frequency of cerebellar atrophy was lower in DLB than in MSA, the frequency of brainstem atrophy, cerebral atrophy, and abnormalities in the putamen (e.g., hyperintensity or hypointensity in lateral putamen on T2-weighted images) were not different among the 4 groups. The duration between performance of MRI and death was shorter in DLB and PD than in MSA (1.9 vs 3.8 years). Hot cross bun sign was noted in 1 patient with MSA, and a hummingbird sign was noted in 1 patient with PSP.

DISCUSSION In this unselected referral autopsy series of patients with antemortem diagnoses of MSA, the diagnostic accuracy was about 62%, which is within the range of other autopsy series.^{1,5,6} This study confirms that MSA can be difficult to differentiate from DLB, PD, and PSP not only in early stages, but also at late stages of the disease process. One of the most intriguing results from the present study is that patients with atypical presentations (e.g., ataxia in PSP) or uncommon clinical features (e.g., dysautonomia in DLB and PD) of DLB, PD, and PSP can be misdiagnosed as MSA. Other studies of clinical

and autopsy studies have demonstrated that autonomic failure can be a feature of DLB,^{16–18} but this fact does not seem to be widely appreciated in clinical practice. Indeed, 6 patients with DLB were initially diagnosed with PD, but the diagnoses were changed to MSA because of developing autonomic failure. Furthermore, 4 patients initially presenting with autonomic failure (orthostatic hypotension in 3 patients) and later developing parkinsonism were diagnosed as MSA. Similar to DLB, 5 patients with PD were misdiagnosed with MSA because of autonomic failure. Three of them had autonomic failure as an initial symptom, adding further evidence that dysautonomia can present another premotor feature of PD.^{19–21} Until now, severe dysautonomia in early stages of PD has been considered an exclusion criterion for PD.^{22–24} Based on our study, clearly this is not the case. In addition to the autonomic failure, some atypical features in PD (e.g., short duration of symptoms and levodopa unresponsiveness) may also contribute to misdiagnosis as MSA. One patient with DLB and 2 patients with PD developed limb ataxia, usually slight dysmetria on finger-to-nose testing and not severe ataxia seen in MSA. Two patients with ataxia had sensory neuropathy, and sensory ataxia may be the etiology.

In this unselected autopsy series of patients with clinically diagnosed MSA, absent or mild cognitive impairment limited correct diagnosis of DLB defined as intermediate or high likelihood CDLB.¹⁴ This contrasts with findings in prospectively studied cohorts recruited from memory disorder clinics where the CDLB neuropathologic criteria are highly correlated with the DLB clinical syndrome.²⁵ The results of this study suggest that a subset of patients in a nonspecialty setting with intermediate to high likelihood of DLB pathology (i.e., limbic or diffuse cortical Lewy bodies and minimal Alzheimer-type pathology) may have an atypical parkinsonian syndrome with minimal

Table 4 MRI findings of pathologically diagnosed MSA compared with non-MSA

Features	MSA	Non-MSA			p Value
		DLB	PD	PSP	
Patients with MRI findings	67 (53/79)	72 (13/18)	29 (2/7)	57 (8/14)	0.17
Years to death, mean ± SD	3.8 ± 2.3	1.9 ± 2.1 ^a	1.5 ± 1.4 ^a	4.1 ± 0.6	0.006
Negative findings	38 (20/53)	54 (7/13)	50 (1/2)	25 (2/8)	0.41
Atrophy of cerebellum	42 (22/53)	8 (1/13) ^a	50 (1/2)	38 (3/8)	0.04
Atrophy of brainstem	23 (12/53)	0 (0/13)	50 (1/2)	25 (2/8)	0.19
Abnormality of putamen	13 (7/53)	8 (1/13)	0 (0/2)	13 (1/8)	0.89
Atrophy of cerebrum	15 (8/53)	38 (5/13)	0 (0/2)	25 (2/8)	0.24

Abbreviations: DLB = dementia with Lewy bodies; MSA = multiple system atrophy; PD = Parkinson disease; PSP = progressive supranuclear palsy.

Values are % (n) or mean ± SD (n).

^ap < 0.05, MSA vs DLB or PD.

cognitive impairment that can be misdiagnosed as MSA. In this autopsy series, only 4/18 patients with DLB underwent formal neuropsychological evaluations, and cognitive impairment might have been overlooked. While cognitive impairment was more frequent in DLB than in MSA, the degree of cognitive impairment in patients with DLB thought to have MSA was not sufficient to diagnose dementia and pathologic analyses showed minimal Alzheimer-type pathology (median Braak NFT stage III and Thal amyloid phase 3). These results suggest that pathologically pure DLB can masquerade as MSA because of absent or mild cognitive impairment in combination with features of autonomic failure or limited response to levodopa.

Most patients with PSP masquerading as MSA presented or developed cerebellar ataxia. Although the presence of prominent, early cerebellar symptoms is an exclusion criterion for clinical diagnosis of PSP,²⁶ 7 patients with PSP in our series had cerebellar ataxia. Furthermore, 3 patients had cerebellar ataxia as an initial and principal symptom. These patients may fit with an atypical form of PSP with cerebellar ataxia (PSP-C).^{27,28} Our findings suggest that when cerebellar ataxia is present in a patient with features of an atypical parkinsonian disorder, physicians should consider PSP in addition to MSA. A recent study has shown that older onset, early falls, and vertical gaze palsy without dysautonomia may differentiate PSP-C from MSA-C.²⁹ Although patients with PSP in our cohort had frequent autonomic failure, older age at onset and the combination of vertical gaze palsy and early falls might be useful in the differential diagnosis of PSP and MSA (33% in PSP vs 4% in MSA).

Even with MRI studies, clinical diagnosis of MSA is challenging. In this retrospective series, 38% of patients with MSA in which imaging results were available had no abnormal MRI findings, and only one had a typical hot cross bun sign. The reason for the low frequency of abnormal findings may be explained by the timing of the MRI. In most cases it was performed relatively early in the disease course, with no clinical indication to repeat scans as the disease progressed. This reflects the nature of clinical practice in America. While longitudinal MRI is frequent in movement disorder research clinics, such is not the case in routine clinical care. In addition, some abnormal findings might have been overlooked because patients were evaluated by general radiologists, whose focus is often on cerebrovascular, traumatic, neoplastic, or other acute processes. Patients with PSP had abnormal findings on MRI at a similar frequency as patients with MSA. Even when a characteristic finding, such as the hummingbird sign, was noted on antemortem MRI, patients with PSP were still misdiagnosed with MSA. Only a few patients with

pathologically confirmed DLB had cerebellar atrophy, brainstem atrophy, or abnormality in the putamen, suggesting that MRI may be helpful in differentiating DLB from MSA. Taken together, the results suggest that MRI is helpful in some patients, but is not reliable for diagnosis of MSA if performed too early in the disease course and not repeated later as the disease progresses.

There are some clear limitations of our study. First, it is a retrospective analysis and is not based on standardized prospective clinical evaluations. Therefore, some clinical symptoms and neurologic signs might be underestimated. Hyposmia is an important preclinical sign of PD,³⁰ but it was not assessed in our study because it was not described in most patients. Second, we restricted the neuroimaging assessment to MRI. Although other modalities such as [¹²³I]-MIBG myocardial scintigraphy are useful for differentiating MSA from other parkinsonian disorders,³¹ it is not widely available in clinical practice. Third, the timing of the clinical examinations and autopsy varied among patients. Patients have different clinical features early compared to late in the disease course, and depending upon the records available, some features at either end of the clinical spectrum may have been missed. Although our scoring system of the quality of the medical records does not reflect these issues, records scored in the 3 or 4 range tended to be written later in the disease course. An inherent limitation of any study using autopsy samples is selection bias, with atypical patients being more likely to come to autopsy than typical patients, as shown for parkinsonian syndromes.^{6,32}

A notable strength of our study is that many of the patients were derived from the community setting rather than specialty clinics, and therefore, our findings may better represent the state of diagnostic accuracy of MSA in general clinical practice. Another strength is that pathologic diagnostic evaluation used the latest methods for detecting α -synuclein and tau pathologies, and the most current pathologic classification systems for MSA, DLB, PD, and PSP. The results serve as a powerful reminder that the misdiagnosis rate can be high in MSA, and that DLB can be a key culprit in causing this confusion, along with PSP and PD. This has implications not only for patient care, but also for research studies that do not have pathologic confirmation.

AUTHOR CONTRIBUTIONS

Shunsuke Koga: conceptualization, execution of the statistical analysis, execution of the project, writing of the first draft. Naoya Aoki: review and critique of the manuscript. Ryan J. Uitti: review and critique of the manuscript. Jay A. Van Gerpen: review and critique of the manuscript. William P. Cheshire: review and critique of the manuscript. Keith A. Josephs: review and critique of the manuscript. Zbigniew K. Wszolek: review and critique of the manuscript. J. William Langston: review and

critique of the manuscript. Dennis W. Dickson: conceptualization, organization of the research project, review and critique of the manuscript.

ACKNOWLEDGMENT

The authors thank the patients who donated brains, their families, and Linda G. Rousseau, Virginia R. Phillips, and Monica Castanedes-Casey for tissue ascertainment and processing.

STUDY FUNDING

No targeted funding reported.

DISCLOSURE

S. Koga receives research support from the Sumitomo Life Welfare and Culture Foundation. N. Aoki receives research support from the Uehara Memorial Foundation. R. Uitti receives research support from the NIH/National Institute of Neurological Disorders and Stroke (P50-NS072187) and NIH/National Institute of Neurological Disorders and Stroke (R01-NS057567), research funding from Advanced Neuromodulation System, Inc./St. Jude Medical, and a gift from Carl Edward Bolch Jr, and Susan Bass Bolch. Dr. Uitti is an editorial board member of *Neurology*[®]. J. van Gerpen receives research funds from the Mayo Clinic CR program and NIH/National Institute of Neurological Disorders and Stroke (P50-NS072187). This research received no specific grant from any funding agency in the public, commercial, or not-for-profit sectors. W. Cheshire is consultant for American Academy of Neurology, Neuro SAE examination writer, 2013; and receives support from NIH, Autonomic Rare Diseases Clinical Research Consortium, 6102, Principal Investigator, 2011–2013; Mayo Clinic Program in Professionalism & Ethics, PPE-5 grant, Principal Investigator, 2013–2014; and is an editorial board member of *Autonomic Neuroscience*. K. Josephs receives research support from the NIH (R01-DC010367, R01-DC012519, R01-AG037491) and the Alzheimer's Association. Dr. Josephs is an editorial board member of *Acta Neuropathologica* and *Neuropathology and Experimental Biology*. Z. Wszolek receives research support from the NIH (P50-NS072187). Dr. Wszolek serves as Co-Editor-in-Chief of *Parkinsonism and Related Disorders*, Associate Editor of the *European Journal of Neurology*, and on the editorial boards of *Neurologia i Neurochirurgia Polska*, the *Medical Journal of the Rzeszow University*, and *Clinical and Experimental Medical Letters*; holds and has contractual rights for receipt of future royalty payments from patents re: A novel polynucleotide involved in heritable Parkinson's disease; and receives royalties from publishing *Parkinsonism and Related Disorders* (Elsevier, 2013, 2014) and the *European Journal of Neurology* (Wiley-Blackwell, 2013, 2014). J. Langston reports receiving consulting and lecture fees from Teva and consulting fees from Merck Serono, Lundbeck, and Iperion, as well as grant support from the Michael J. Fox Foundation, Department of Defense, the California Institute for Regenerative Medicine (CIRM TRI-01246 and TTI1-019665), and NIH (U54-ES012077). Dr. Langston serves as Co-Editor-in-Chief of *Journal of Parkinson's Disease*. D. Dickson receives research support from the NIH (P50-AG016574, P50-NS072187, P01-AG003949) and CurePSP: Foundation for PSP CBD and Related Disorders. Dr. Dickson is an editorial board member of *Acta Neuropathologica*, *Annals of Neurology*, *Brain*, *Brain Pathology*, and *Neuropathology*, and he is Editor-in-Chief of *American Journal of Neurodegenerative Disease* and *International Journal of Clinical and Experimental Pathology*. Go to Neurology.org for full disclosures.

Received November 13, 2014. Accepted in final form March 10, 2015.

REFERENCES

1. Wenning GK, Tison F, Ben Shlomo Y, Daniel SE, Quinn NP. Multiple system atrophy: a review of 203 pathologically proven cases. *Mov Disord* 1997;12:133–147.
2. Geser F, Wenning GK, Seppi K, et al. Progression of multiple system atrophy (MSA): a prospective natural history study by the European MSA Study Group (EMSA SG). *Mov Disord* 2006;21:179–186.
3. Fanciulli A, Wenning GK. Multiple-system atrophy. *N Engl J Med* 2015;372:249–263.

4. Gilman S, Wenning GK, Low PA, et al. Second consensus statement on the diagnosis of multiple system atrophy. *Neurology* 2008;71:670–676.
5. Osaki Y, Wenning GK, Daniel SE, et al. Do published criteria improve clinical diagnostic accuracy in multiple system atrophy? *Neurology* 2002;59:1486–1491.
6. Hughes AJ, Daniel SE, Ben-Shlomo Y, Lees AJ. The accuracy of diagnosis of parkinsonian syndromes in a specialist movement disorder service. *Brain* 2002;125:861–870.
7. Ozawa T, Paviour D, Quinn NP, et al. The spectrum of pathological involvement of the striatonigral and olivopontocerebellar systems in multiple system atrophy: clinicopathological correlations. *Brain* 2004;127:2657–2671.
8. Uchikado H, DelleDonne A, Uitti R, Dickson DW. Coexistence of PSP and MSA: a case report and review of the literature. *Acta Neuropathol* 2006;111:186–192.
9. Wider C, Ross OA, Nishioka K, et al. An evaluation of the impact of MAPT, SNCA and APOE on the burden of Alzheimer's and Lewy body pathology. *J Neurol Neurosurg Psychiatry* 2012;83:424–429.
10. Braak H, Braak E. Neuropathological staging of Alzheimer-related changes. *Acta Neuropathol* 1991;82:239–259.
11. Thal DR, Rub U, Orantes M, Braak H. Phases of A beta-deposition in the human brain and its relevance for the development of AD. *Neurology* 2002;58:1791–1800.
12. Trojanowski JQ, Revesz T. Proposed neuropathological criteria for the post mortem diagnosis of multiple system atrophy. *Neuropathol Appl Neurobiol* 2007;33:615–620.
13. Kosaka K, Yoshimura M, Ikeda K, Budka H. Diffuse type of Lewy body disease: progressive dementia with abundant cortical Lewy bodies and senile changes of varying degree: a new disease? *Clin Neuropathol* 1984;3:185–192.
14. McKeith IG, Dickson DW, Lowe J, et al. Diagnosis and management of dementia with Lewy bodies: third report of the DLB Consortium. *Neurology* 2005;65:1863–1872.
15. Dickson DW, Braak H, Duda JE, et al. Neuropathological assessment of Parkinson's disease: refining the diagnostic criteria. *Lancet Neurol* 2009;8:1150–1157.
16. Horimoto Y, Matsumoto M, Akatsu H, et al. Autonomic dysfunctions in dementia with Lewy bodies. *J Neurol* 2003;250:530–533.
17. Thaisethawatkul P, Boeve BF, Benarroch EE, et al. Autonomic dysfunction in dementia with Lewy bodies. *Neurology* 2004;62:1804–1809.
18. Kanazawa M, Sanpei K, Toyoshima Y, Kawachi I, Honma Y, Takahashi H. An autopsy case of dementia with Lewy bodies showing autonomic failure and dementia as the initial symptoms. *Mov Disord* 2007;22:1212–1213.
19. Bonuccelli U, Lucetti C, Del Dotto P, et al. Orthostatic hypotension in de novo Parkinson disease. *Arch Neurol* 2003;60:1400–1404.
20. Langston JW. The Parkinson's complex: parkinsonism is just the tip of the iceberg. *Ann Neurol* 2006;59:591–596.
21. Chaudhuri KR, Schapira AH. Non-motor symptoms of Parkinson's disease: dopaminergic pathophysiology and treatment. *Lancet Neurol* 2009;8:464–474.
22. Gelb DJ, Oliver E, Gilman S. Diagnostic criteria for Parkinson disease. *Arch Neurol* 1999;56:33–39.
23. Hughes AJ, Daniel SE, Kilford L, Lees AJ. Accuracy of clinical diagnosis of idiopathic Parkinson's disease: a clinico-pathological study of 100 cases. *J Neurol Neurosurg Psychiatry* 1992;55:181–184.

24. Massano J, Bhatia KP. Clinical approach to Parkinson's disease: features, diagnosis, and principles of management. *Cold Spring Harb Perspect Med* 2012;2:a008870.
25. Fujishiro H, Ferman TJ, Boeve BF, et al. Validation of the neuropathologic criteria of the third consortium for dementia with Lewy bodies for prospectively diagnosed cases. *J Neuropathol Exp Neurol* 2008;67:649–656.
26. Litvan I, Agid Y, Calne D, et al. Clinical research criteria for the diagnosis of progressive supranuclear palsy (Steele-Richardson-Olszewski syndrome): report of the NINDS-SPSP international workshop. *Neurology* 1996;47:1–9.
27. Kanazawa M, Shimohata T, Toyoshima Y, et al. Cerebellar involvement in progressive supranuclear palsy: a clinicopathological study. *Mov Disord* 2009;24:1312–1318.
28. Iwasaki Y, Mori K, Ito M, Tatsumi S, Mimuro M, Yoshida M. An autopsied case of progressive supranuclear palsy presenting with cerebellar ataxia and severe cerebellar involvement. *Neuropathology* 2013;33:561–567.
29. Kanazawa M, Tada M, Onodera O, Takahashi H, Nishizawa M, Shimohata T. Early clinical features of patients with progressive supranuclear palsy with predominant cerebellar ataxia. *Parkinsonism Relat Disord* 2013;19:1149–1151.
30. Ponsen MM, Stoffers D, Booij J, van Eck-Smit BL, Wolters E, Berendse HW. Idiopathic hyposmia as a preclinical sign of Parkinson's disease. *Ann Neurol* 2004;56:173–181.
31. Braune S, Reinhardt M, Schnitzer R, Riedel A, Lucking CH. Cardiac uptake of [123I]MIBG separates Parkinson's disease from multiple system atrophy. *Neurology* 1999;53:1020–1025.
32. Maraganore DM, Anderson DW, Bower JH, McDonnell SK, Rocca WA. Autopsy patterns for Parkinson's disease and related disorders in Olmsted County, Minnesota. *Neurology* 1999;53:1342–1344.

Save These Dates for AAN CME Opportunities!

Mark these dates on your calendar for exciting continuing education conferences by the American Academy of Neurology. Learn more at AAN.com/conferences.

AAN Fall Conference

- October 16–18, 2015, Las Vegas, NV, The Cosmopolitan of Las Vegas

AAN Annual Meeting

- April 15–21, 2016, Vancouver, BC, Canada, Vancouver Convention Centre

Introducing Stackly

Organize. Disseminate. Collaborate. Discover.



With simple tools for collecting, organizing, and sharing research materials, Stackly is the new center of your research world.

- Share what you find and discover what others share
- Collaborate with colleagues on topics that matter to you most

Stackly will integrate with your web browser and work directly with all Neurology® Journals as well as other publication sites. Access Stackly on the home page and to the right of each article. Visit <http://www.neurology.org/site/includefiles/homepage/stackly.xhtml> to learn more and start stacking for FREE.

Neurology[®]

When DLB, PD, and PSP masquerade as MSA: An autopsy study of 134 patients

Shunsuke Koga, Naoya Aoki, Ryan J. Uitti, et al.

Neurology 2015;85:404-412 Published Online before print July 2, 2015

DOI 10.1212/WNL.0000000000001807

This information is current as of July 2, 2015

Updated Information & Services	including high resolution figures, can be found at: http://n.neurology.org/content/85/5/404.full
Supplementary Material	Supplementary material can be found at: http://n.neurology.org/content/suppl/2016/04/10/WNL.0000000000001807.DC1
References	This article cites 32 articles, 11 of which you can access for free at: http://n.neurology.org/content/85/5/404.full#ref-list-1
Citations	This article has been cited by 4 HighWire-hosted articles: http://n.neurology.org/content/85/5/404.full##otherarticles
Subspecialty Collections	This article, along with others on similar topics, appears in the following collection(s): Dementia with Lewy bodies http://n.neurology.org/cgi/collection/dementia_with_lewy_bodies Multiple system atrophy http://n.neurology.org/cgi/collection/multiple_system_atrophy Parkinson's disease/Parkinsonism http://n.neurology.org/cgi/collection/parkinsons_disease_parkinsonism Progressive supranuclear palsy http://n.neurology.org/cgi/collection/progressive_supranuclear_palsy
Permissions & Licensing	Information about reproducing this article in parts (figures, tables) or in its entirety can be found online at: http://www.neurology.org/about/about_the_journal#permissions
Reprints	Information about ordering reprints can be found online: http://n.neurology.org/subscribers/advertise

Neurology® is the official journal of the American Academy of Neurology. Published continuously since 1951, it is now a weekly with 48 issues per year. Copyright © 2015 American Academy of Neurology. All rights reserved. Print ISSN: 0028-3878. Online ISSN: 1526-632X.

